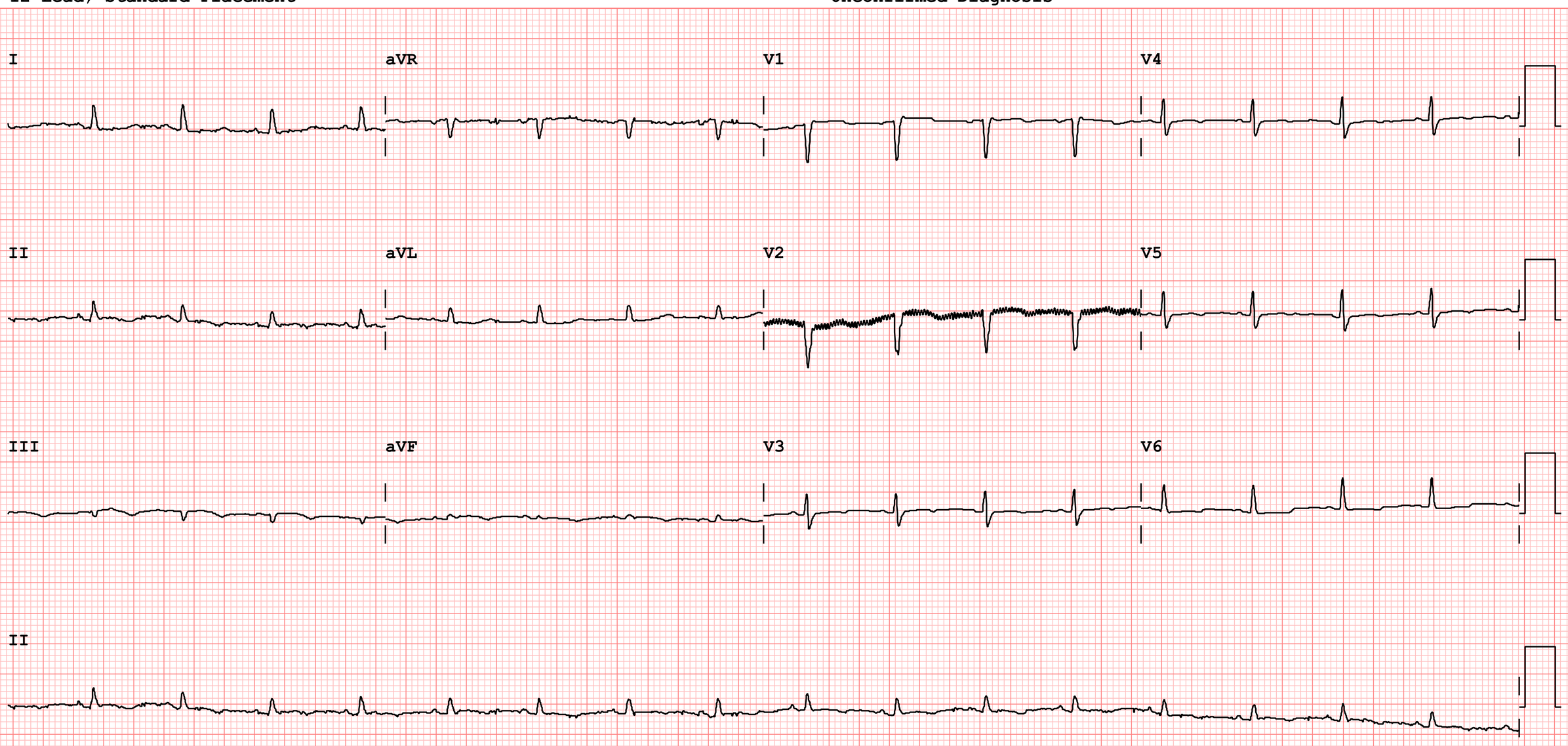
ETTA PARIJATHAM 29/12/2022 13:56:44

70 Years Female SRINIVASA HEART CENTRE,HNK,WGL.

Rate	101	. SINUS TACHYCARDIA.....rate> 99
RR	594	. LOW VOLTAGE, EXTREMITY AND PRECORDIAL LEADS.....extremity<0.5mV, precordial<1.0mV
PR	109	. PROBABLE ANTEROSEPTAL INFARCT, OLD.....Q >30mS & abn ST-T, V1-V2
QRSD	70	
QT	353	
QTcB	458	
QTcF	420	
--AXIS--		
P	34	
QRS	15	
T	-30	

- ABNORMAL ECG -

12 Lead; Standard Placement Unconfirmed Diagnosis



Device: Speed: 25 mm/sec Limb: 10 mm/mV Chest: 10.0 mm/mV F 60~ 0.15-150 Hz 100B CL P?